179. Terminal button



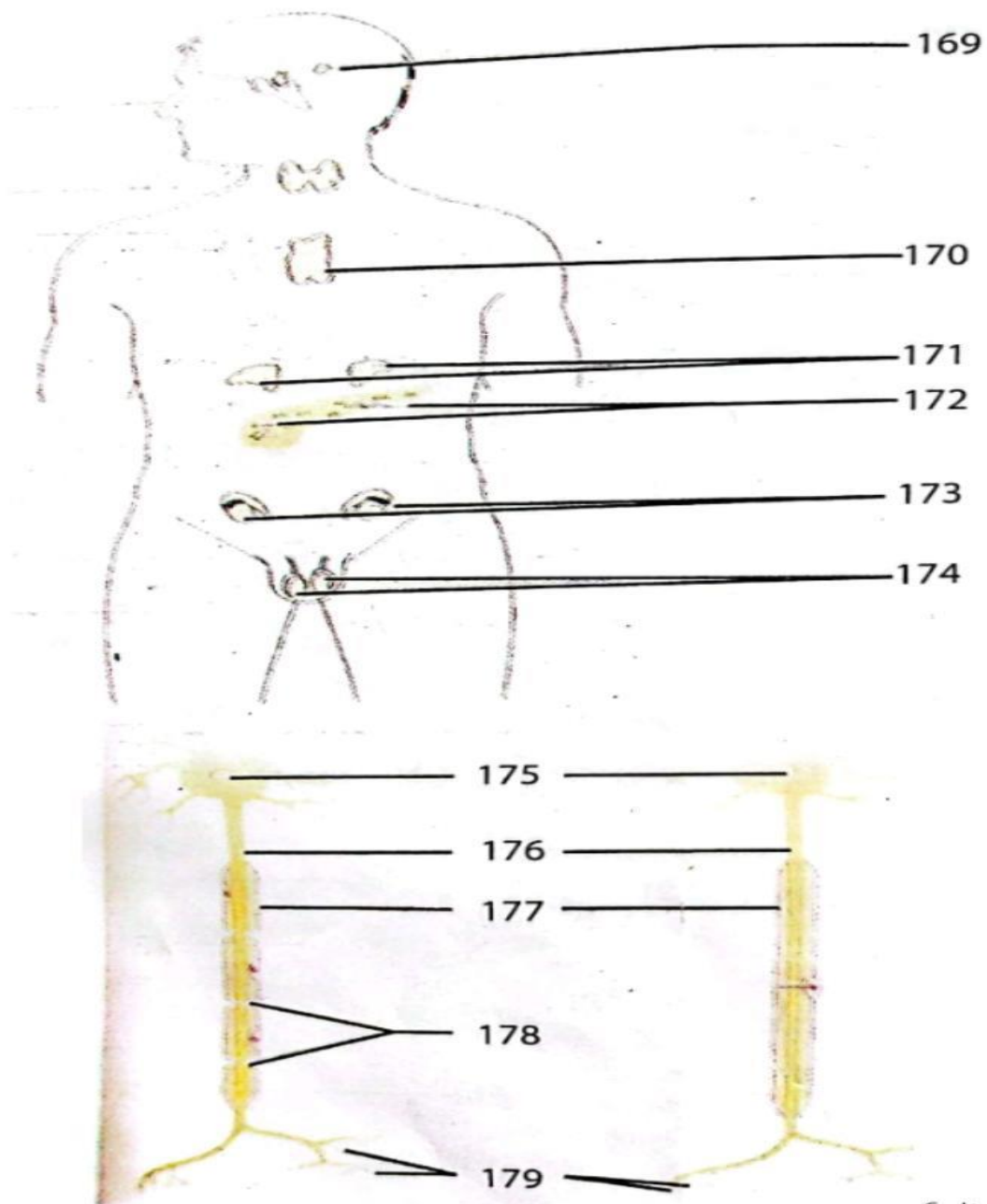

180. Ampulla of anterior semicircular canal

181. Utricle

182. Saccule

183. Cochlear duct

184. Temporal bone

185. Malleus

186. Incus

- 187. Stapes
- 188. Semicircular canal
- 189. Cochlear
- 190. Pharyngotympanic(auditory)tube
- 191. Lobule
- 192. Pulmonary artery
- 193. Pulmonary vein
- 194. Pulmonary circulation
- 195. Systemic circulation
- 196. Sacroiliac joint
- 197. Anterior superior iliac spine
- 198. Head of femor
- 199. Symphysis pubis

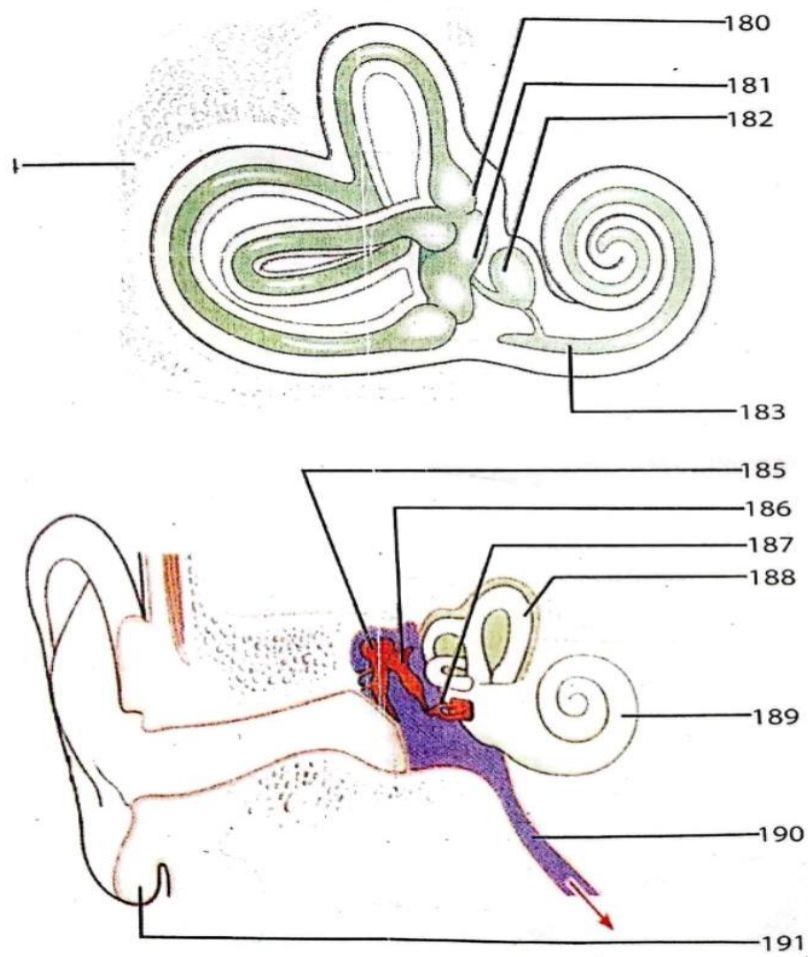

200. Acetabulum



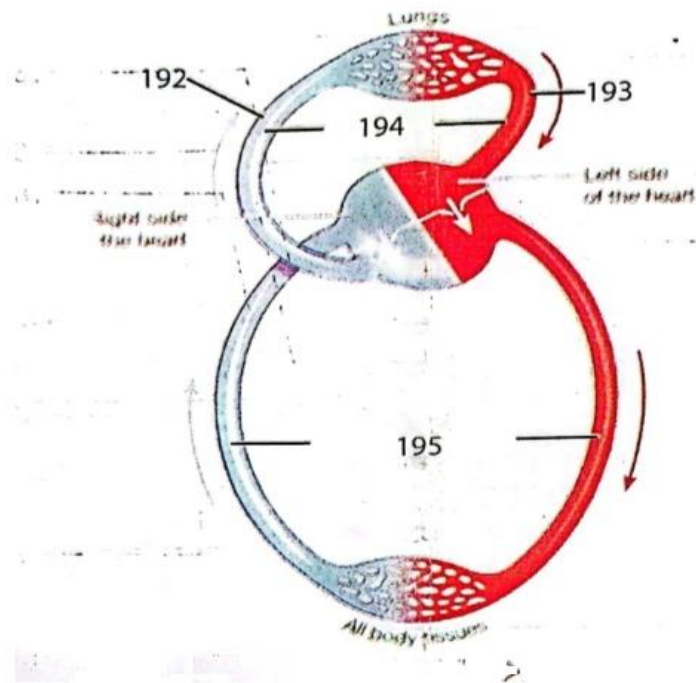

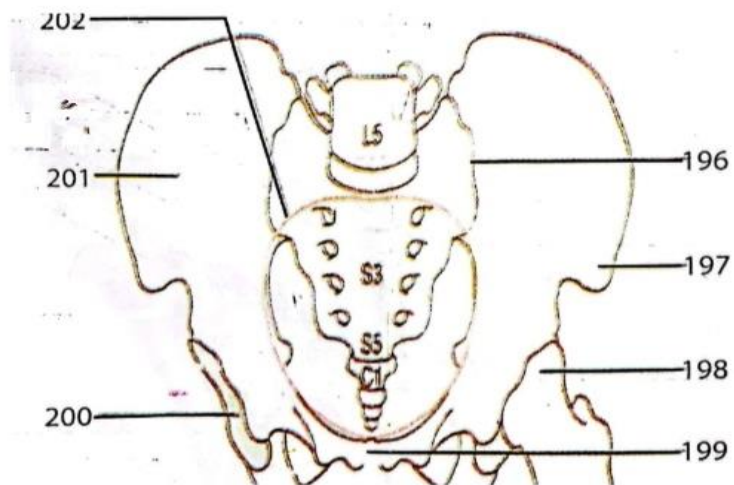

- 201. Ilium
- 202. Brim of the pelvis
- 203. Interstitial part
- 204. Uterine tube
- 205. Ampulla
- 206. Round ligament

- 207. Cervix
- 208. Ovarian ligament
- 209. Deference duct
- 210. Seminalvesicles
- 211. Ejaculatory duct
- 212. Prostate gland



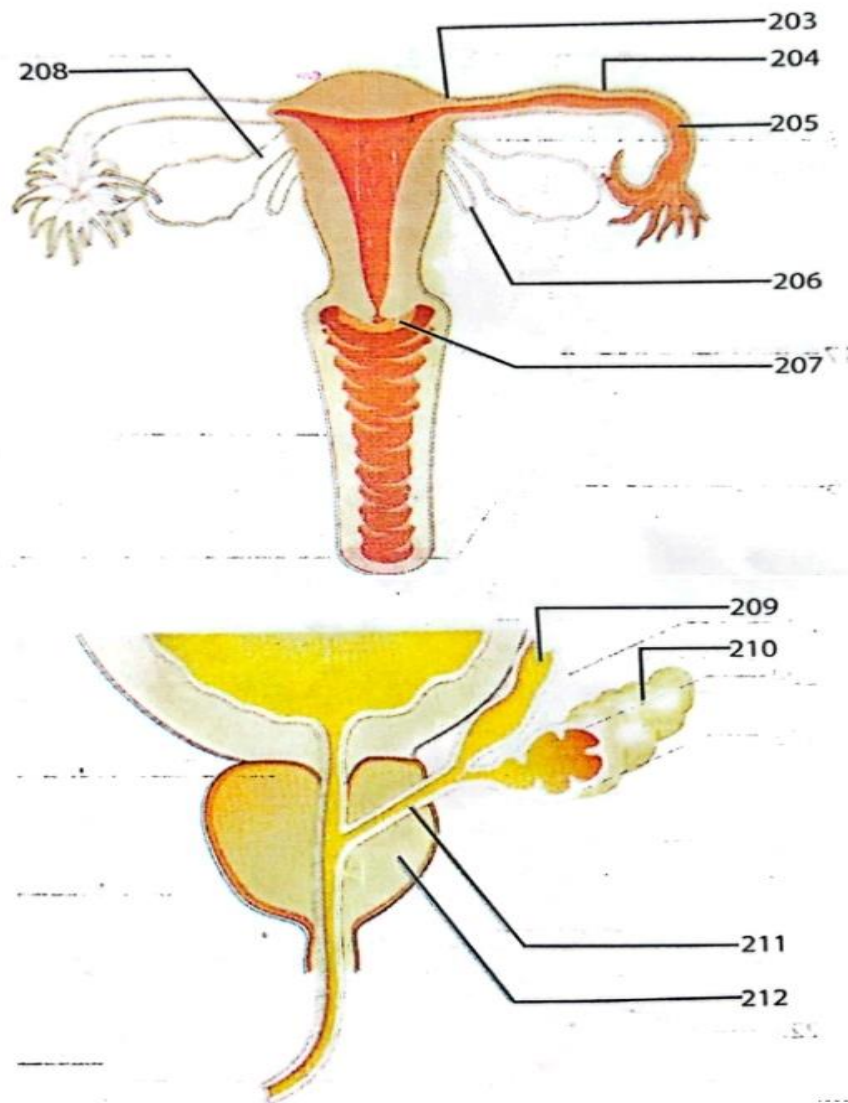

- 213. Deferent duct
- 214. Epididymis
- 215. Prepuce

- 216. Glans penis
- 217. Urethra
- 218. Bladder
- 219. Deferent duct
- 220. Epididymis
- 221. Efferent ductules
- 222. Lobules
- 223. Septum of the testes
- 224. Tunica albuginea
- 225. Tunica vaginalis



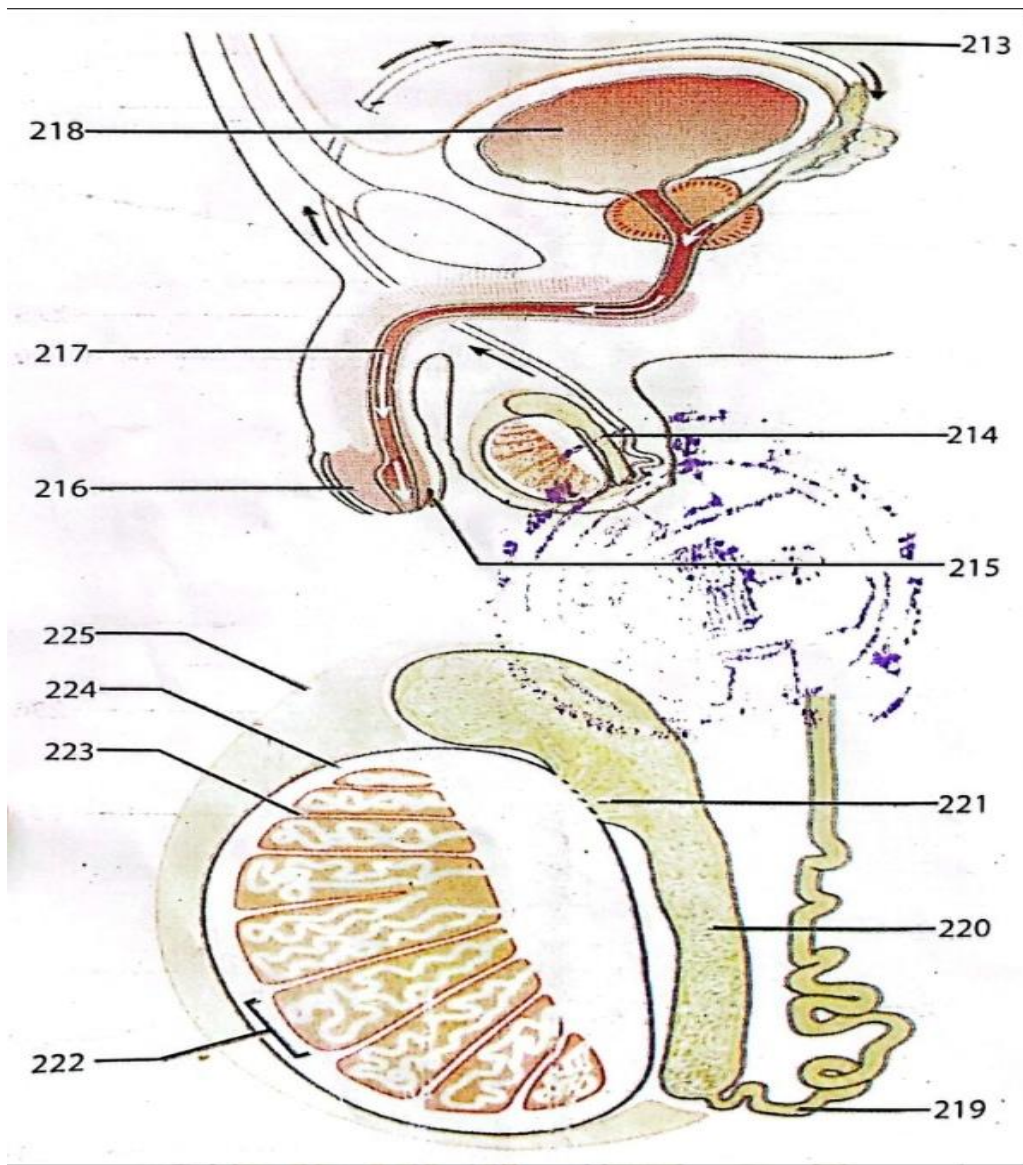

- 226. Sacrum
- 227. Rectouterine pouch(of Douglas)
- 228. Rectum
- 229. Vagina
- 230. Pubic bone
- 231. Vesicouterine pouch
- 232. Uterus
- 233. Ureter
- 234. Pelvis
- 235. Minor calyx
- 236. Cortex
- 237. Medulla pyramid
- 238. Papilla of medulla

239. Major calyx



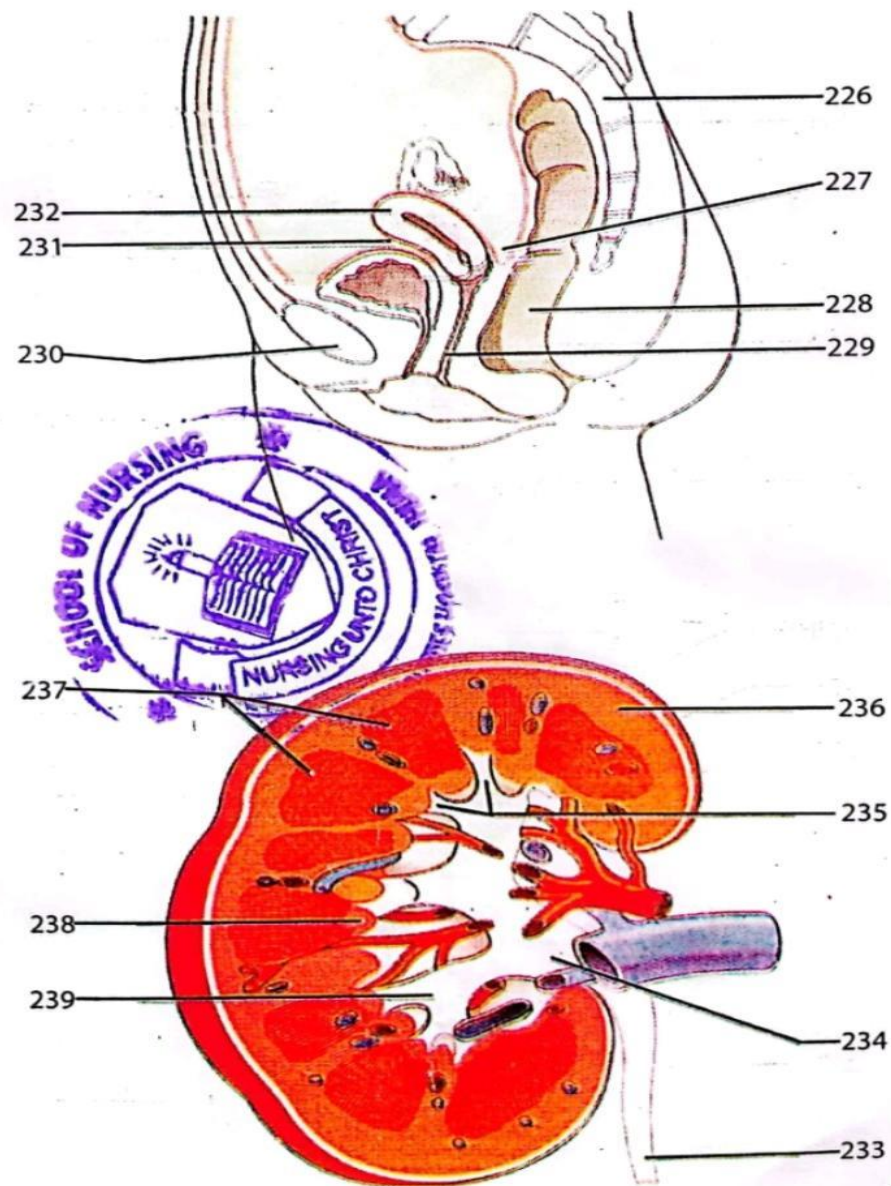

- 240. Left pulmonary artery
- 241. Left pulmonary vein
- 242. Aortic valve
- 243. Septum
- 244. Superior Vena Cava
- 245. Right pulmonary vein
- 246. Right atrioventricular valve (tricuspid valve)
- 247. Distal convoluted tubule
- 248. Collecting duct

- 249. Loop of Henle (medullary loop)
- 250. Proximal convoluted tubule
- 251. Glomerular (Bowman's capsule)
- 252. Afferent arteriole



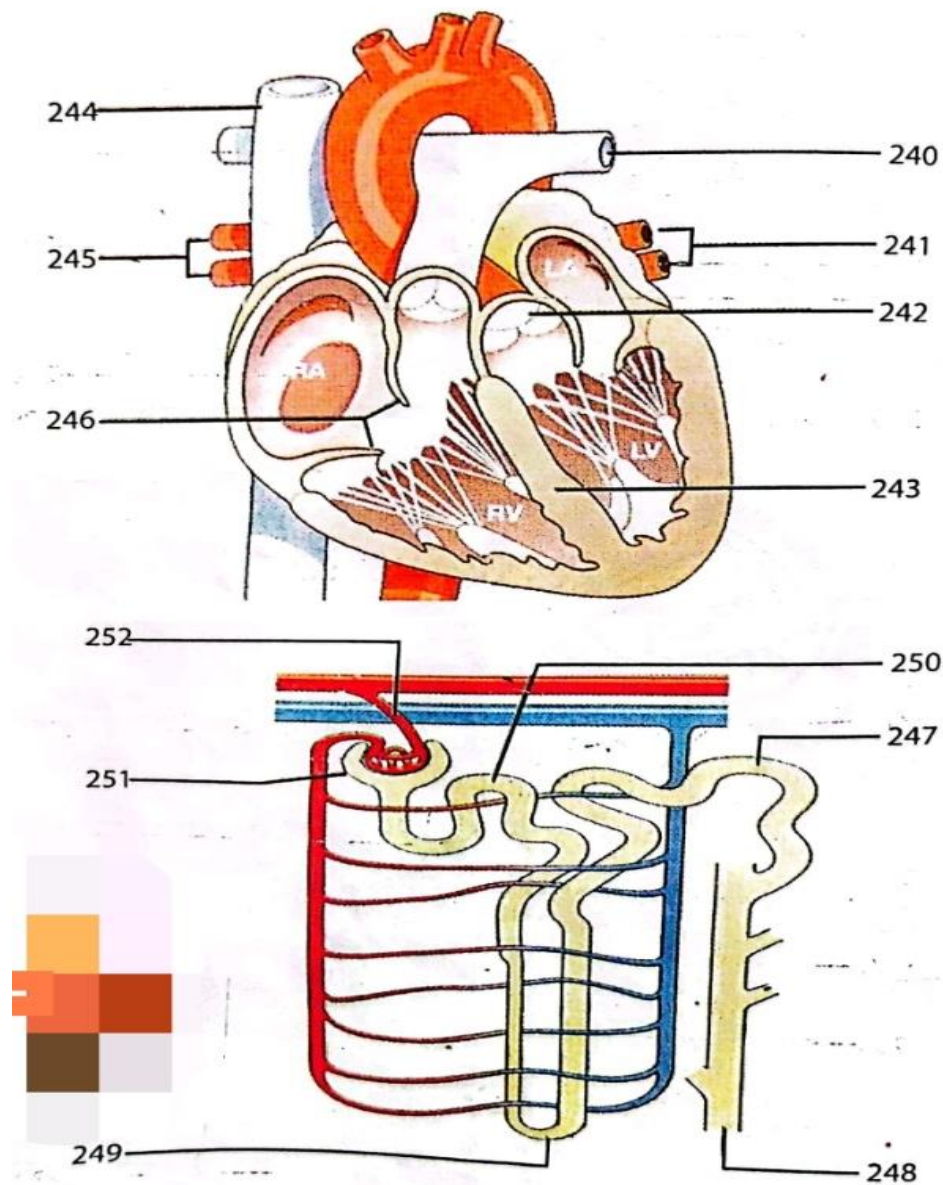

- 253. Superior lobe
- 254. Inferior lobe
- 255. Base
- 256. Pulmonary vein
- 257. Left bronchus
- 258. Apex
- 259. Aorta

- 260. Pancreas
- 261. Pancreatic duct
- 262. Interior of duodenum
- 263. Hepatopancreatic ampulla
- 264. Cystic duct
- 265. Portal vein



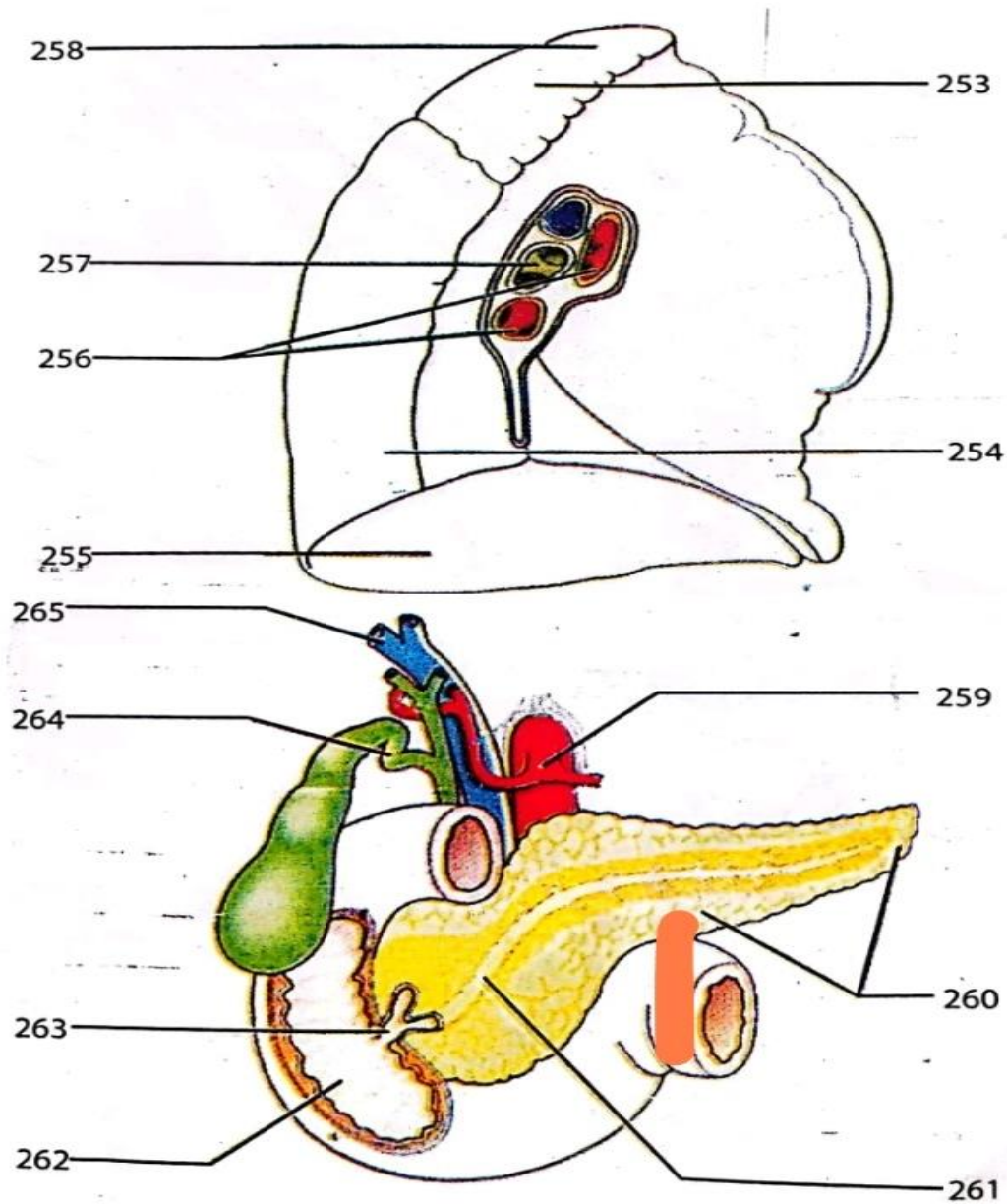

- 266. Pacinian corpuscle
- 267. Sweat gland
- 268. Hair root
- 269. Arrector pilli muscle

- 270. Sebaceous gland
- 271. Dermal papilla
- 272. Hair shaft
- 273. Mature ovarian follicle
- 274. Ovum
- 275. Liquor follicle
- 276. Corpus luteum
- 277. Corpus albicans
- 278. Blood vessel



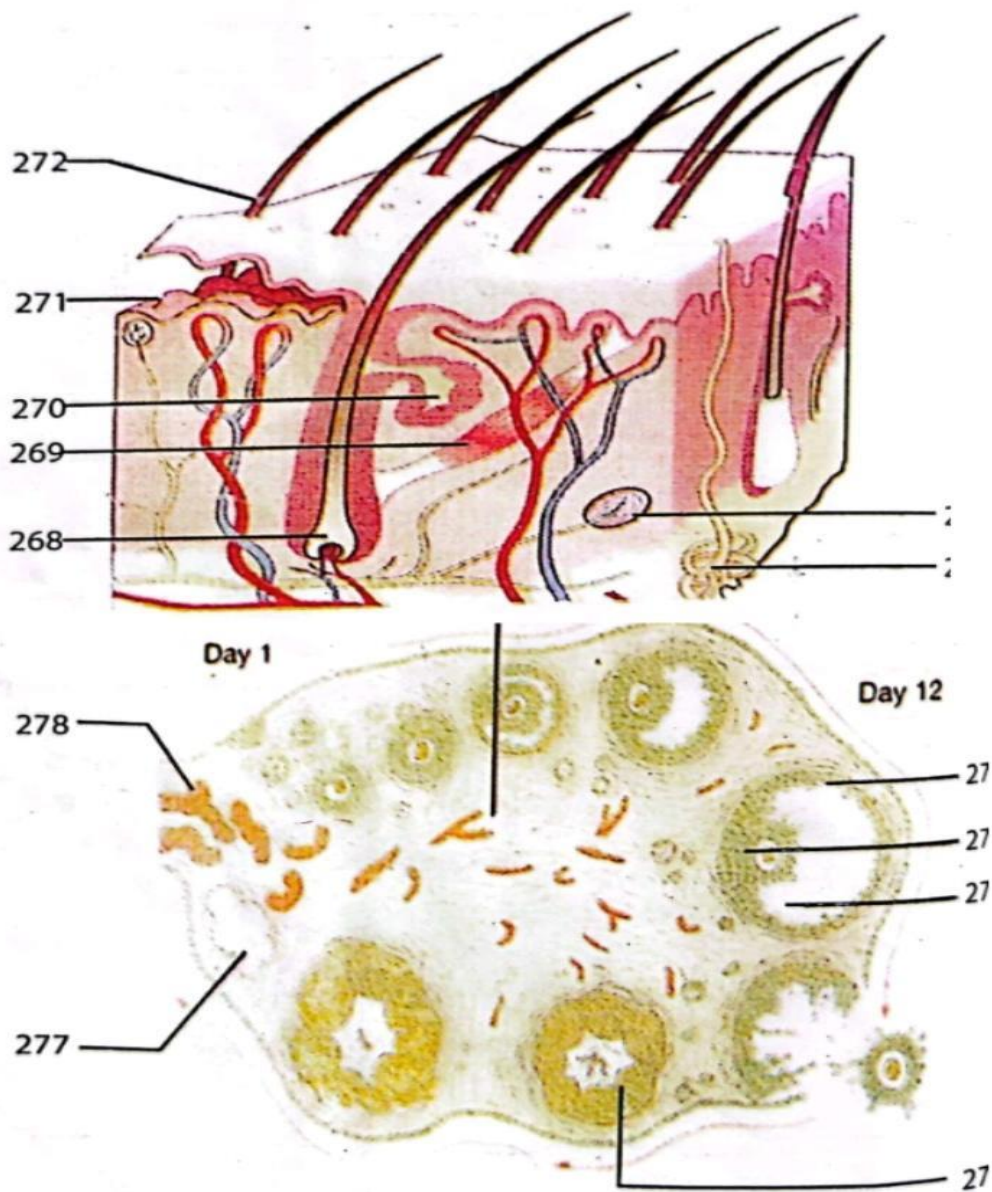

- 279. Medulla